

2023-11-15 12:57:39

Data for reference only:

<< Conclusions >>

Name :heng

Sex :Male Age :49

Section: 1

RoomID:

BedID:

ID:

Operator: hh

Custom1:

Custom2:

Custom3:

HR bpm : 59

PR Interval ms : 222

P Duration ms : 120

QRS Duration ms : 131

T Duration ms : 184

QT/QTc ms : 407/405

P/QRS/T Axis deg : 60.8/-142.7/25.3

R(V5)/S(V1) mV : 1.01/0.14

R(V5)+S(V1) mV : 1.14

Severity Right axis deviation;
Completeness Right Bundle branch block;
I AV block;
possible old inferior MI;

****Report need physician confirm****

Physician: _____

AUTO 10mm/mV

10mm/mV

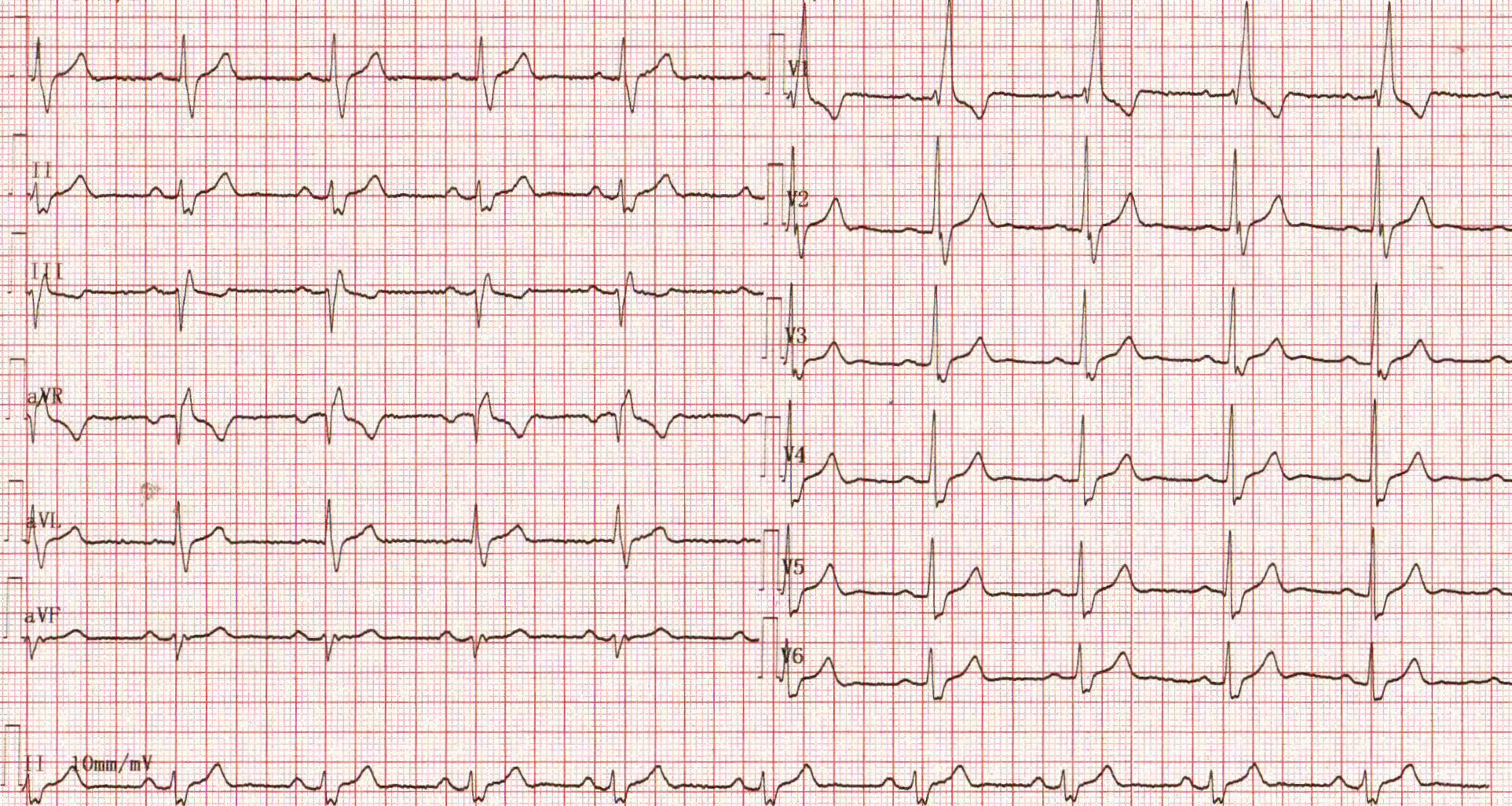

25mm/s EMC25Hz+DFT0.5Hz