

20240108125440

CHEA SARY

E

558

R
PA

Preah Ket Mealea Hospital

08/01/2024

12:56:16

ERECT



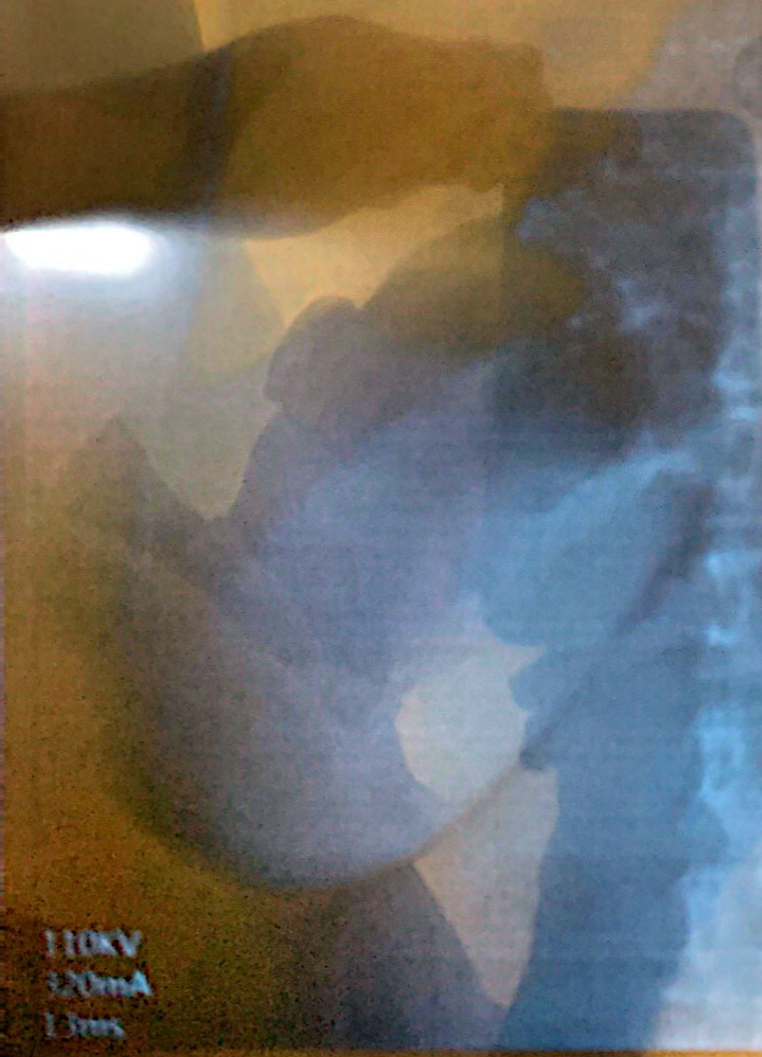

110KV
120mA
13ms

W/L: 596/1400
Mindray Co., Ltd.



អគាររូបភាពវេជ្ជសាស្ត្រ
Medical Imaging

ព្រះរាជាណាចក្រកម្ពុជា
ជាតិ សាសនា ព្រះមហាក្សត្រ

General x-ray report

Patient's name: CHEA SARY

age 55

Gender F

Request by Dr:

Department

History:

Date 08/01/2024

TECHNIQUE Chest PA Upright view

FINDINGS

Patchy reticular opacity both lungs para-hilar noted, mostly left side

Unclear both heart border seen, flattening right diaphragmatic dome seen

Unclear left diaphragmatic dome noted

No pleural effusion

The bony thorax unremarkable

IMPRESSION

Pneumonia

Dr MONH SRIN