

2022-02-21 05:00:48

Data for reference only:

<< Conclusions >>

Name :bun lok

Sex :Male

Age :62

Section: 167

RoomID:

BedID:

ID:

Operator: hh

Custom1:

Custom2:

Custom3:

HR [bpm] : 57

PR Interval [ms] : 197

P Duration [ms] : 120

QRS Duration [ms] : 84

T Duration [ms] : 188

QT/QTc [ms] : 398/388

P/QRS/T Axis [deg] : 54.4/14.6/-0.4

R(V5)/S(V1) [mV] : 2.28/0.79

R(V5)+S(V1) [mV] : 3.07

Sinus mode Bradycardia,

Longitudinal Left axis deviation;

No Completeness Right Bundle branch block;

aVF V4 V5 Abnormal T wave;

****Report need physician confirm****

Physician: _____

AUTO 10mm/mV



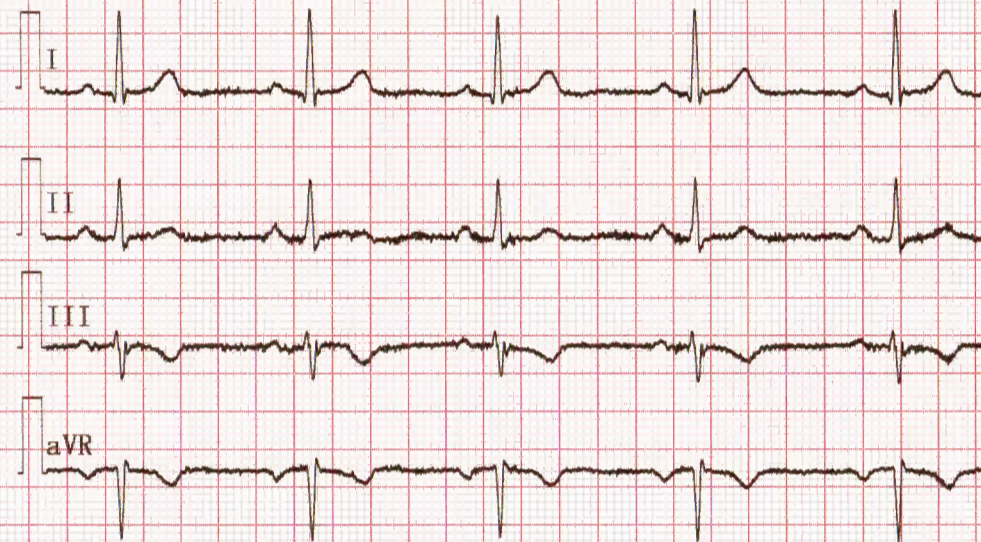

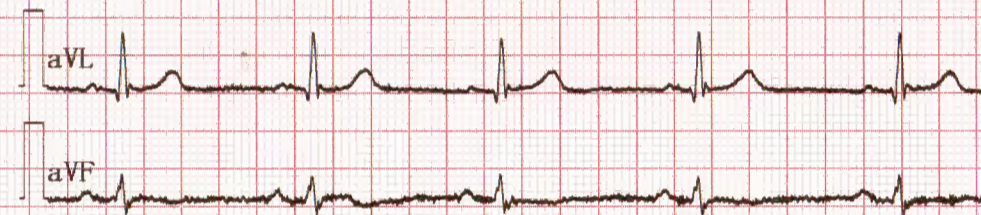

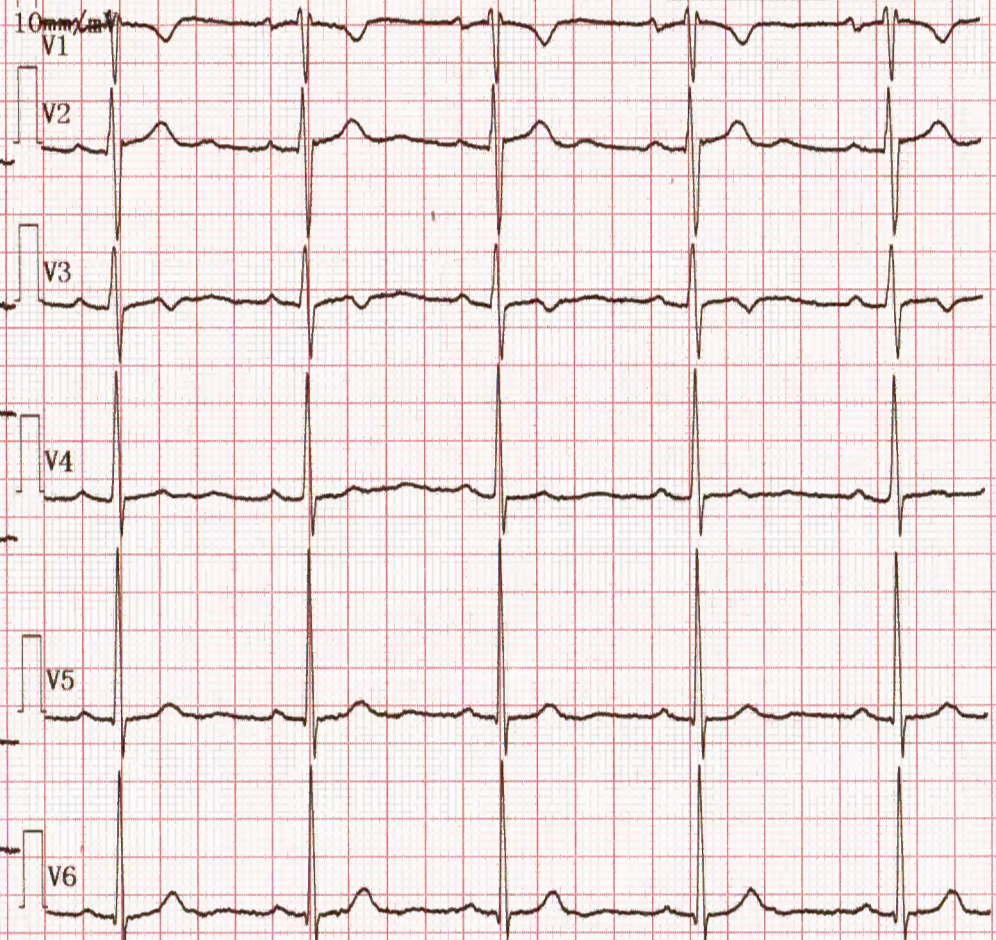

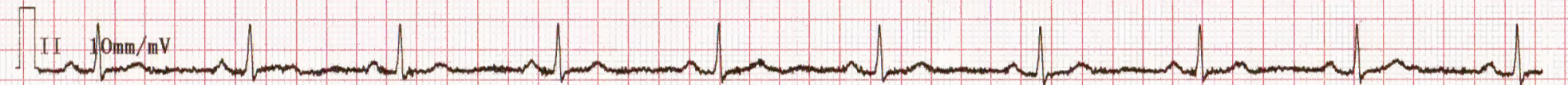

25mm/s AC50Hz+DFT0.5Hz