

2022-03-24 07:50:28

Name :nou choeun

Sex :Male Age :64

Section: 167

RoomID: \_\_\_\_\_

BedID: \_\_\_\_\_

ID: \_\_\_\_\_

Operator: hh

Custom1: \_\_\_\_\_

Custom2: \_\_\_\_\_

Custom3: \_\_\_\_\_

Data for reference only:

|              |     |                  |
|--------------|-----|------------------|
| HR           | bpm | : 67             |
| PR Interval  | ms  | : 161            |
| P Duration   | ms  | : 118            |
| QRS Duration | ms  | : 77             |
| T Duration   | ms  | : 263            |
| QT/QTc       | ms  | : 390/413        |
| P/QRS/T Axis | deg | : 53.1/14.4/16.0 |
| R(V5)/S(V1)  | mV  | : 1.08/0.38      |
| R(V5)+S(V1)  | mV  | : 1.47           |

<< Conclusions >>

Normal Sinus Rhythm;  
Longitudinal left axis deviation;  
possible old inferior MI;

**\*\*Report need physician confirm\*\***

Physician: \_\_\_\_\_

AUTO 10mm/mV



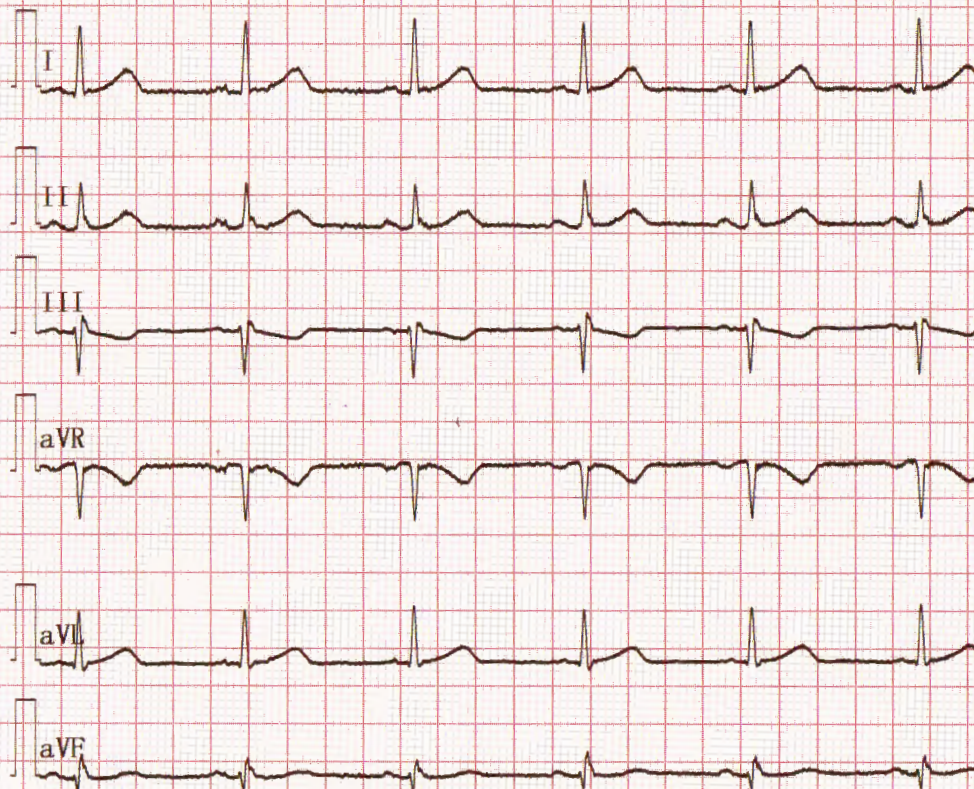

10mm/mV



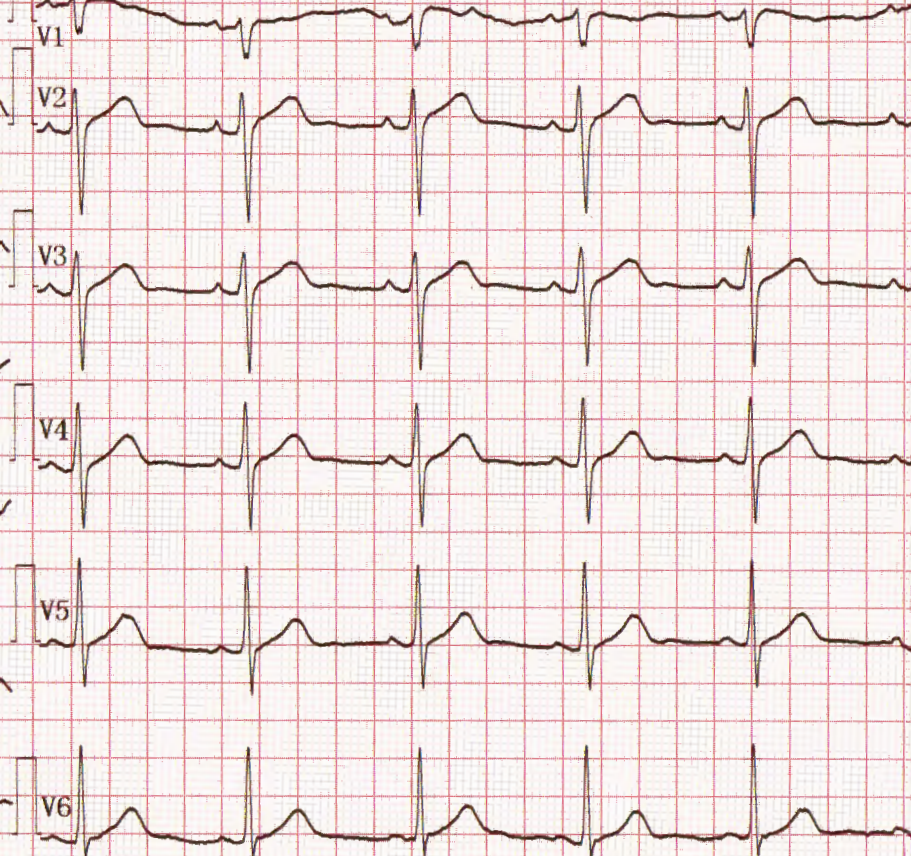

II 10mm/mV

25mm/s AC50Hz+DFT0.5Hz