

2022-03-31 05:43:41

Name :mom rotha

Sex :Female Age :68

Section: 167

RoomID:

BedID:

ID:

Operator: hh

Custom1:

Custom2:

Custom3:

Data for reference only:

|              |     |                  |
|--------------|-----|------------------|
| HR           | bpm | : 73             |
| PR Interval  | ms  | : 175            |
| P Duration   | ms  | : 113            |
| QRS Duration | ms  | : 73             |
| T Duration   | ms  | : 264            |
| QT/QTc       | ms  | : 411/452        |
| P/QRS/T Axis | deg | : 76.1/35.3/60.2 |
| R(V5)/S(V1)  | mV  | : 0.91/0.44      |
| R(V5)+S(V1)  | mV  | : 1.35           |

<< Conclusions >>

Normal Sinus Rhythm;  
Cardiac electric axis normal.

**\*\*Report need physician confirm\*\***

AUTO 10mm/mV



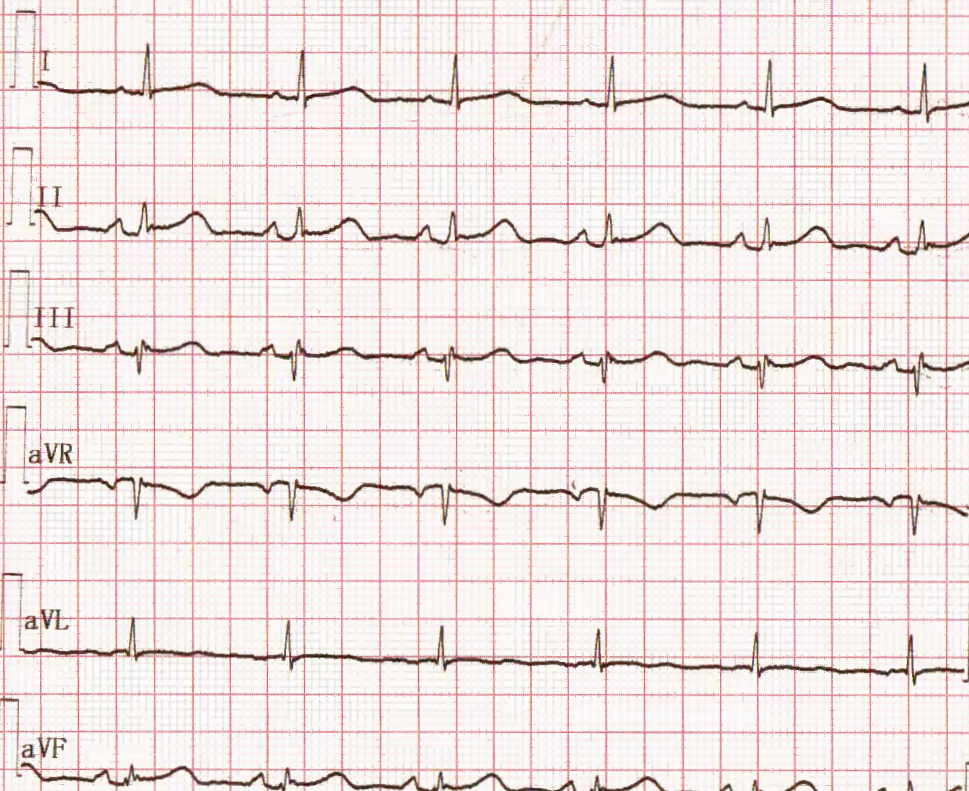

10mm/mV



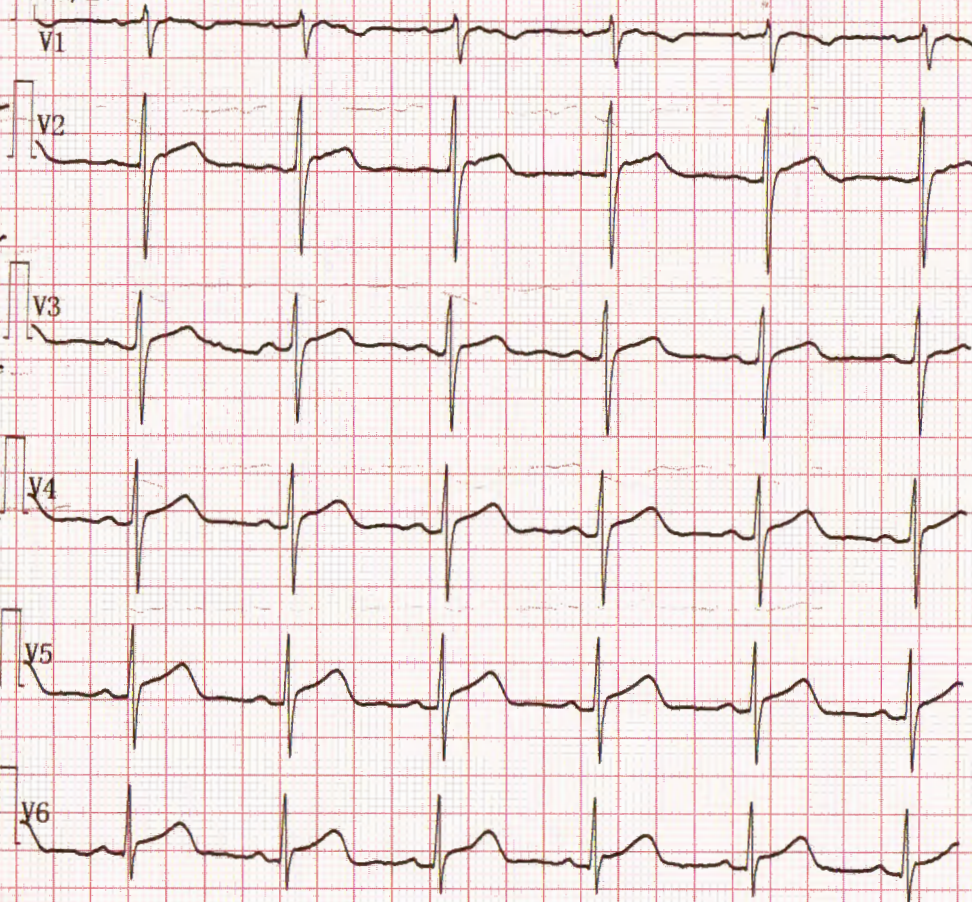

Physician:



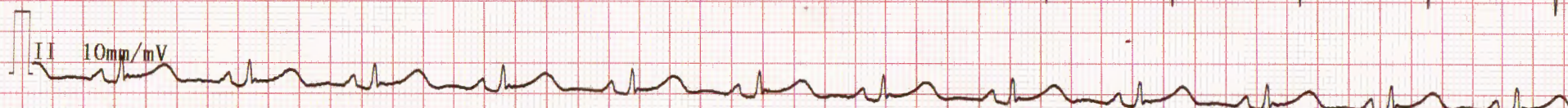

25mm/s AC50Hz+DFT0.5Hz